ALLURI SAMBAIAH 22/06/2022 15:09:31

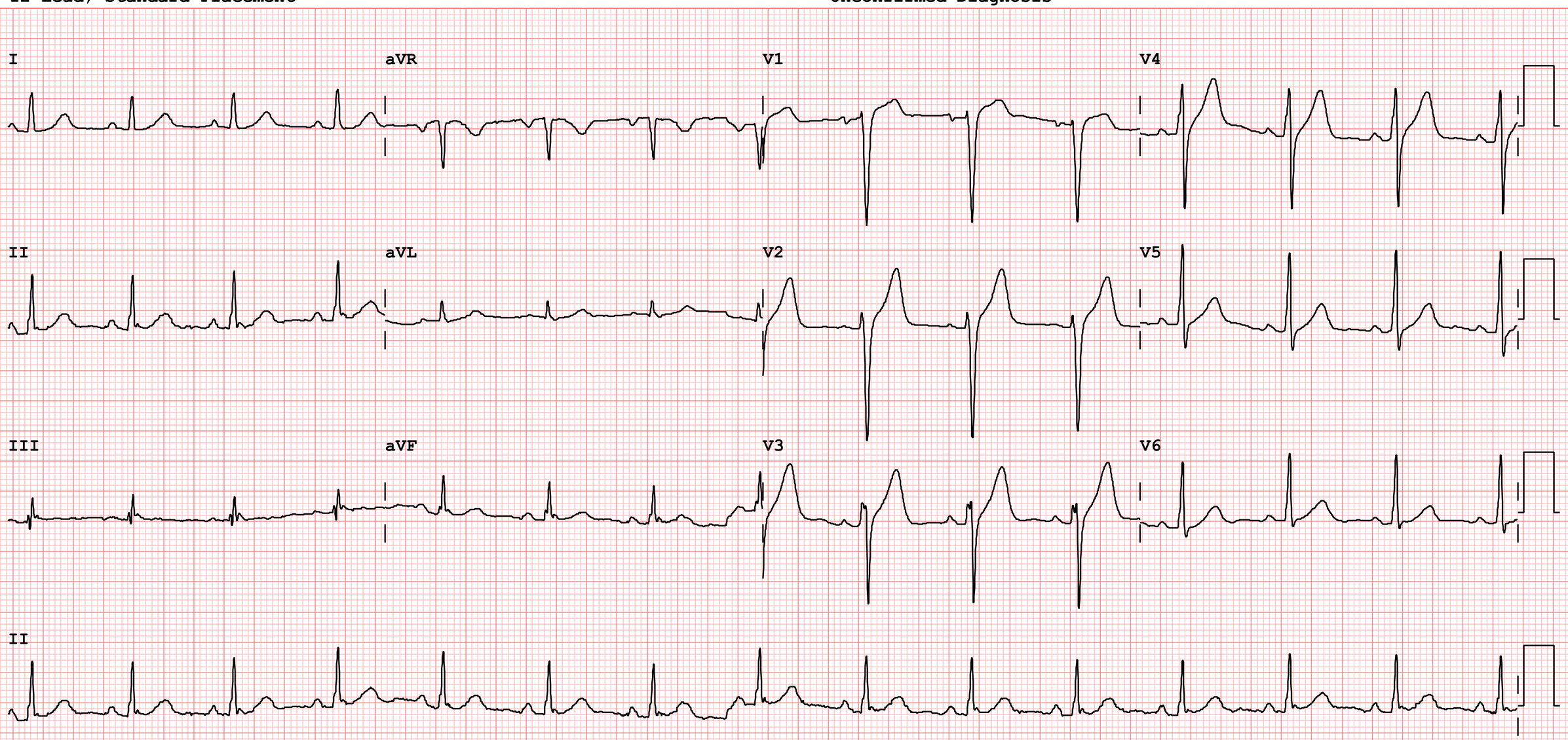
50 Years Male SRINIVASA HEART CENTRE,HNK,WGL.

Rate	86	. SINUS RHYTHM	normal P axis, V-rate 50- 99
RR	698	. ANTERIOR INFARCT, POSSIBLY ACUTE	ST >0.15mV, upright T, V2-V5
PR	139	. BASELINE WANDER IN LEAD(S) V1,V6	
QRSD	95		
QT	341		
QTcB	408		
QTcF	384		
--AXIS--			
P	47		
QRS	52		
T	33		

- ABNORMAL ECG -

>>> Acute MI <<<

12 Lead; Standard Placement Unconfirmed Diagnosis



Device: Speed: 25 mm/sec Limb: 10 mm/mV Chest: 10.0 mm/mV F 60~ 0.15-150 Hz 100B CL P?